عکسهای مربوط به این قسمت دنتکست

دکتر فواد شهابیان



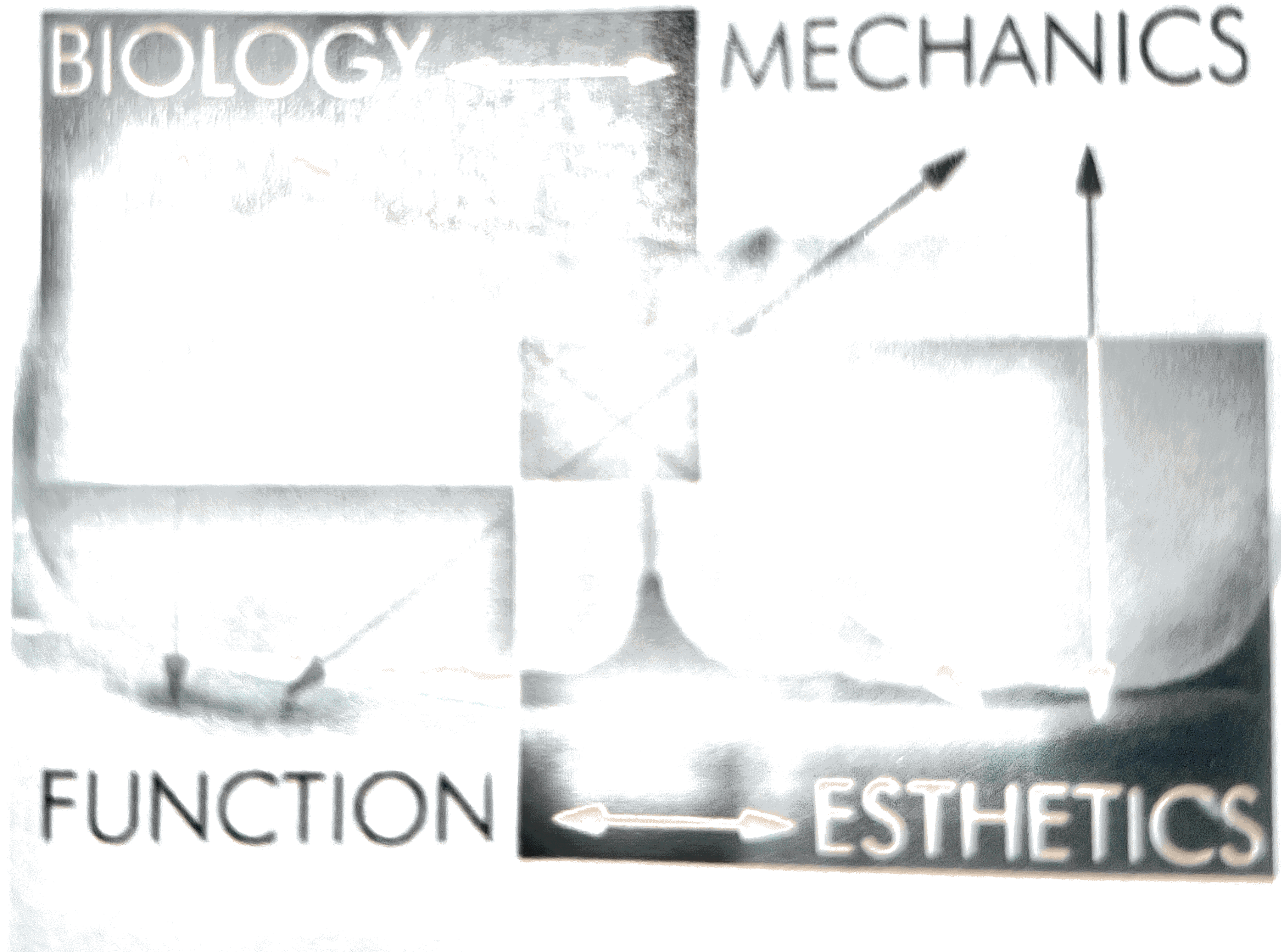

دکتر فواد شهابیان



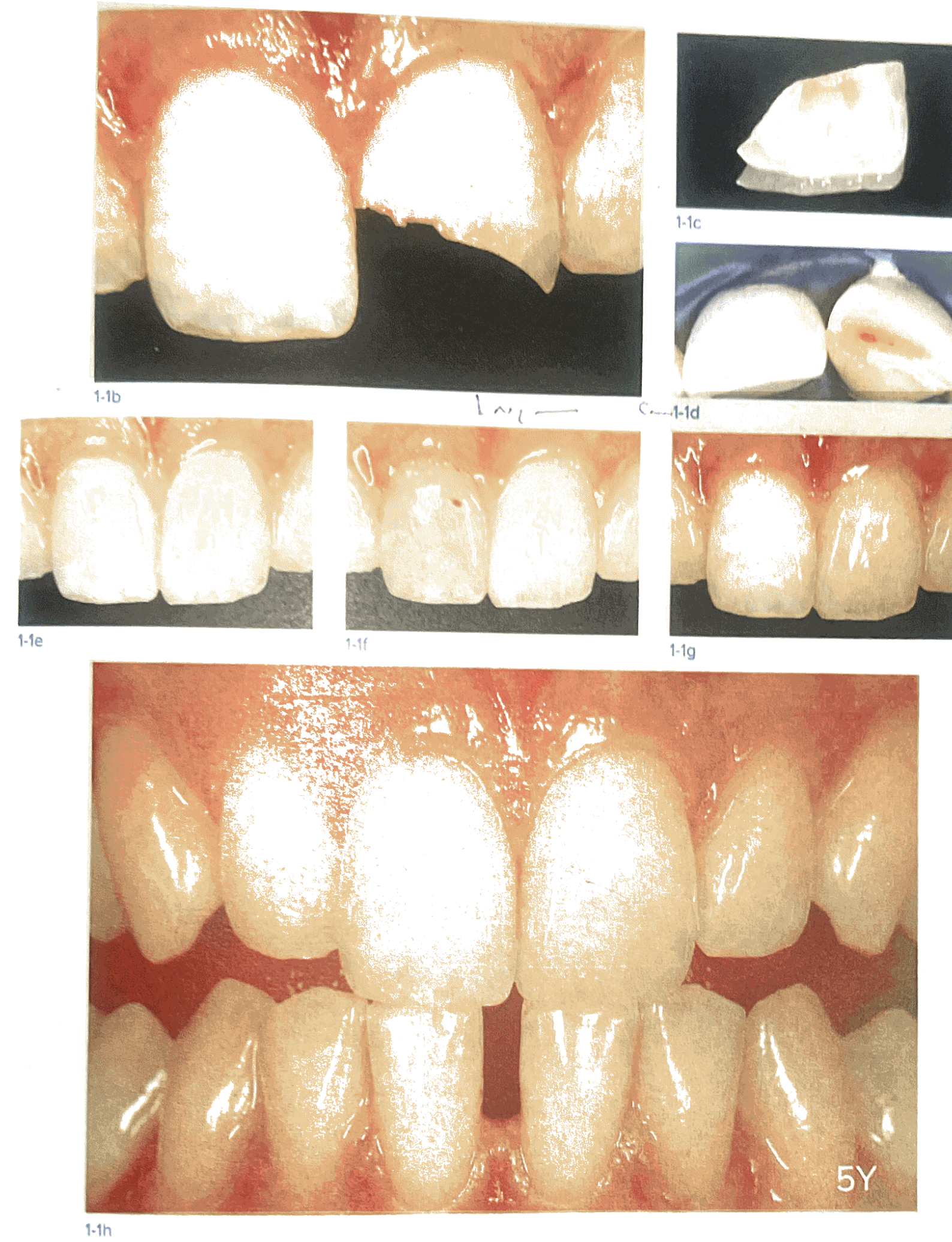

دکتر فواد شهابیان

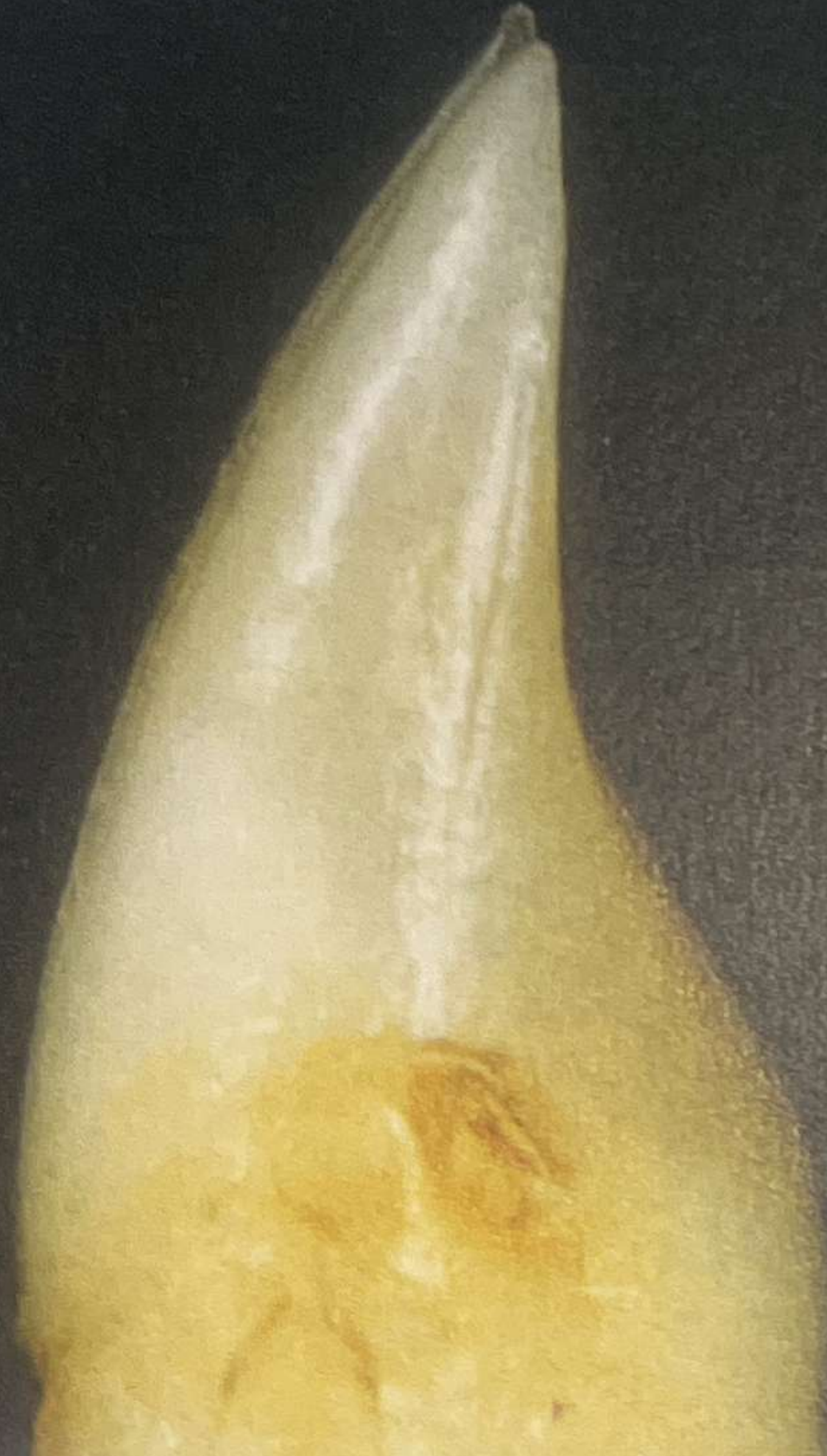

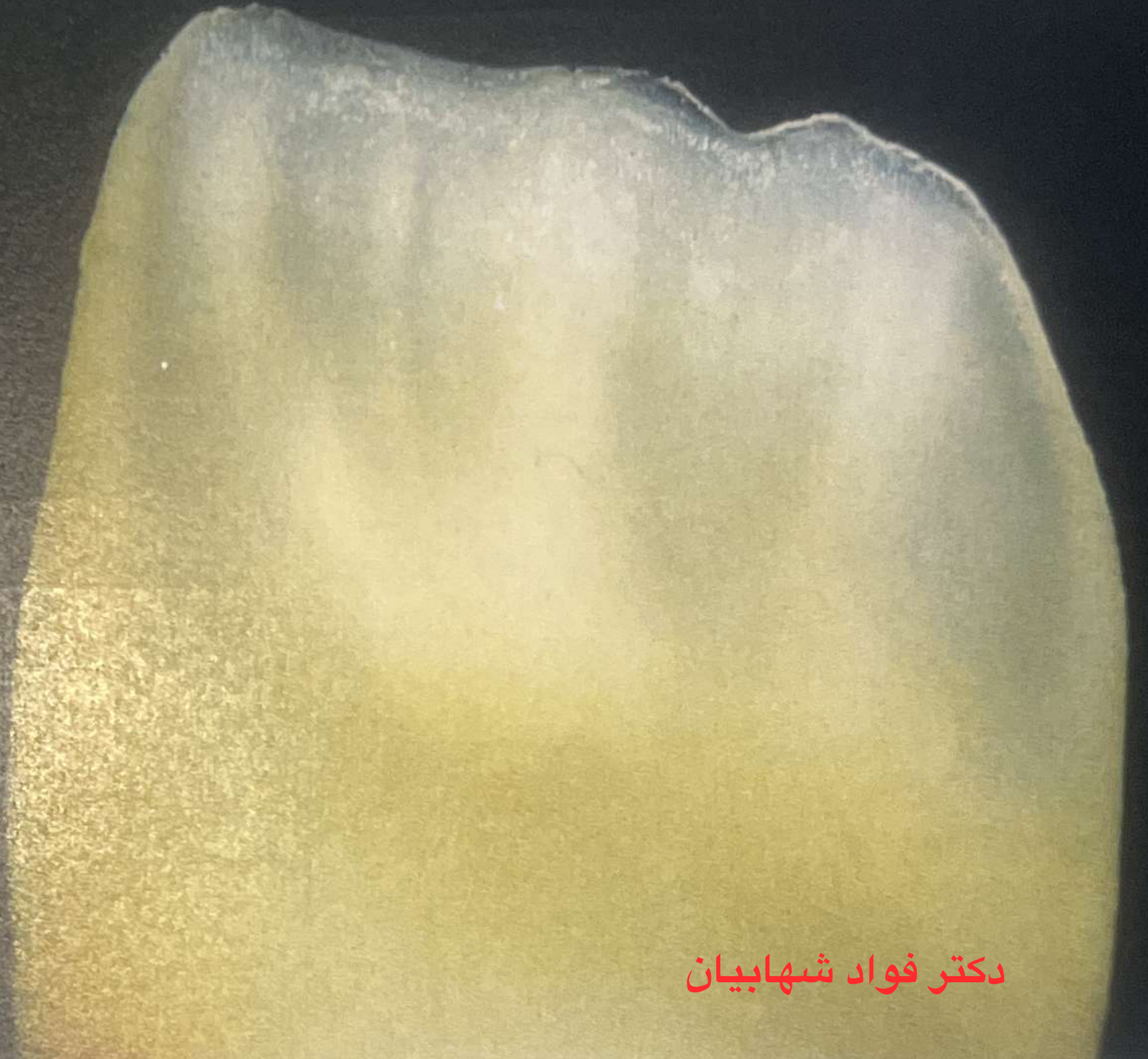

دکتر فواد شهابیان

DENTIN



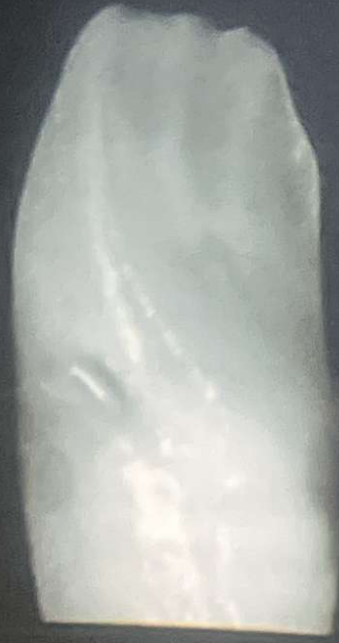

DENTIN + ENAMEL



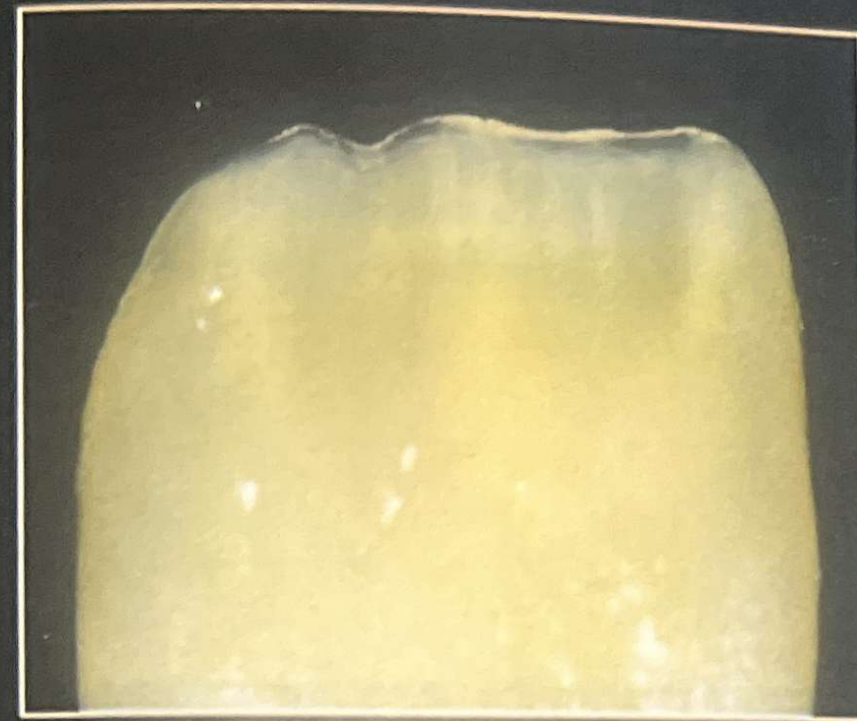

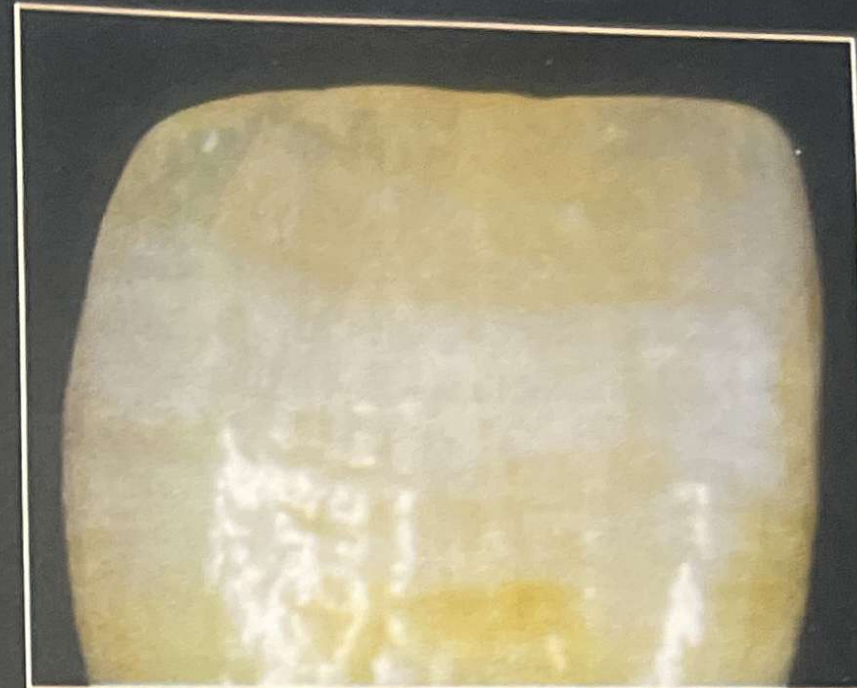

50 N



DENTIN

50 N



DENTIN + ENAMEL



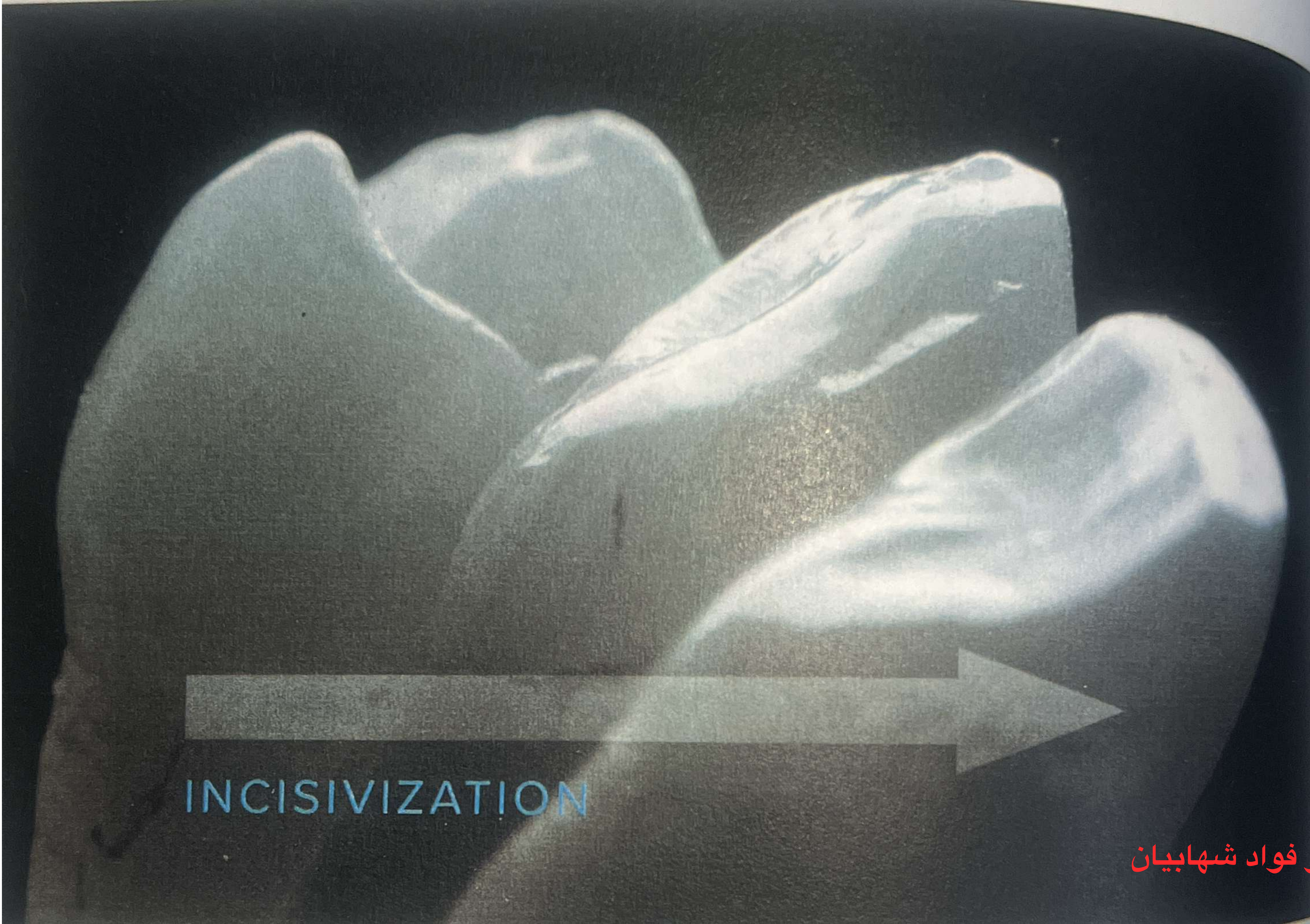

INCISIVIZATION

دکتر فواد شهابیان



1-3b



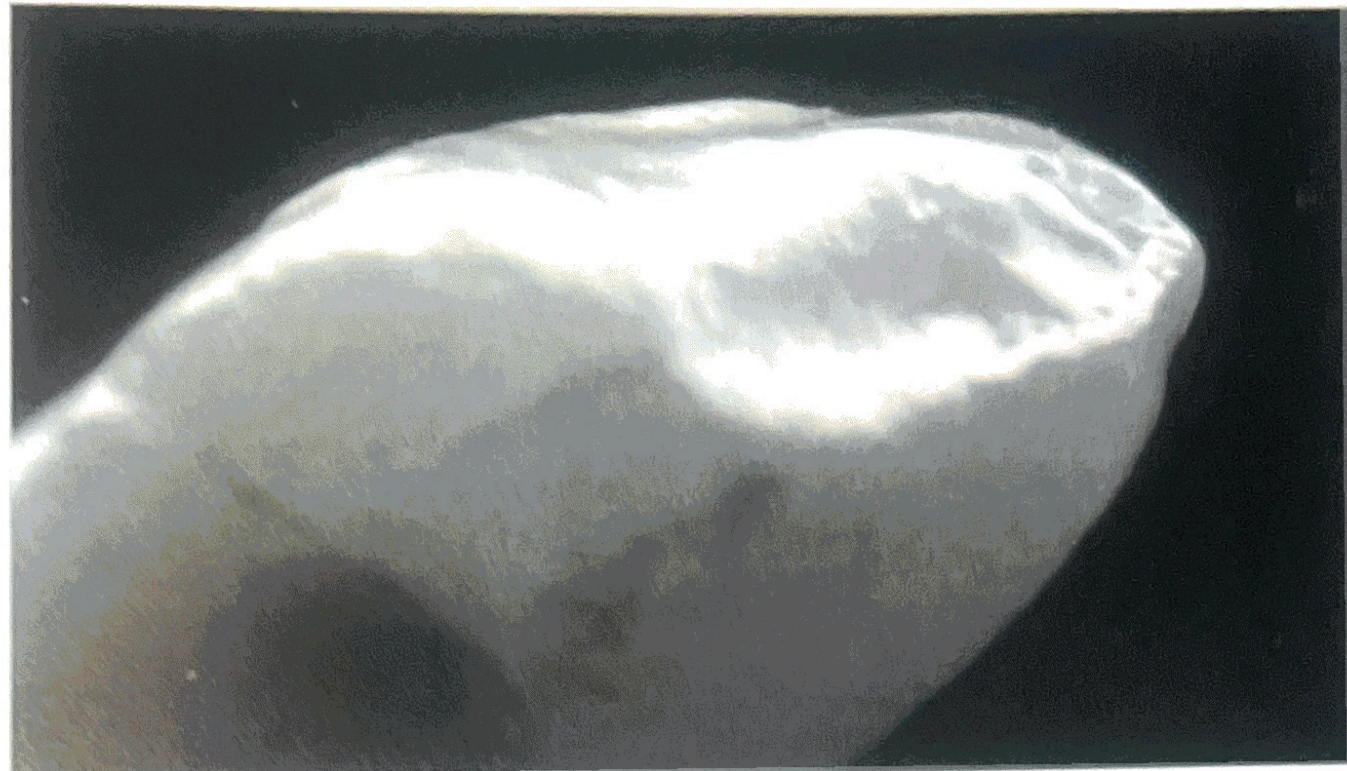

1-3c



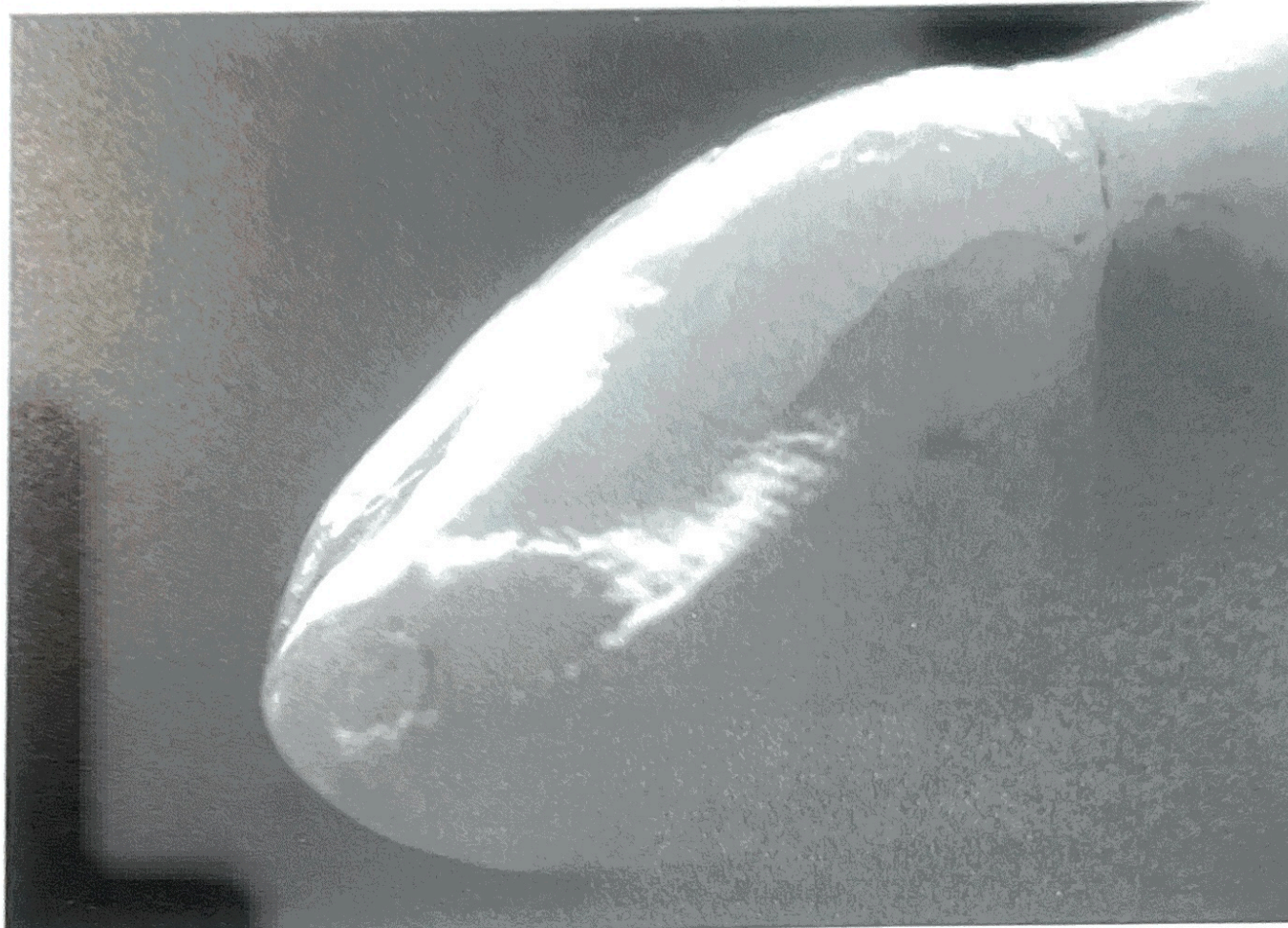

1-3d

FIG 1-3 Basic anatomy of the anterior dentition. Comparative views showing functional surfaces of extracted teeth. Palatal surfaces of canines (a, center; b, right; c and d) display soft and convex curvatures compared to the concavities of incisors (b, left).

دکتر فواد شهابیان



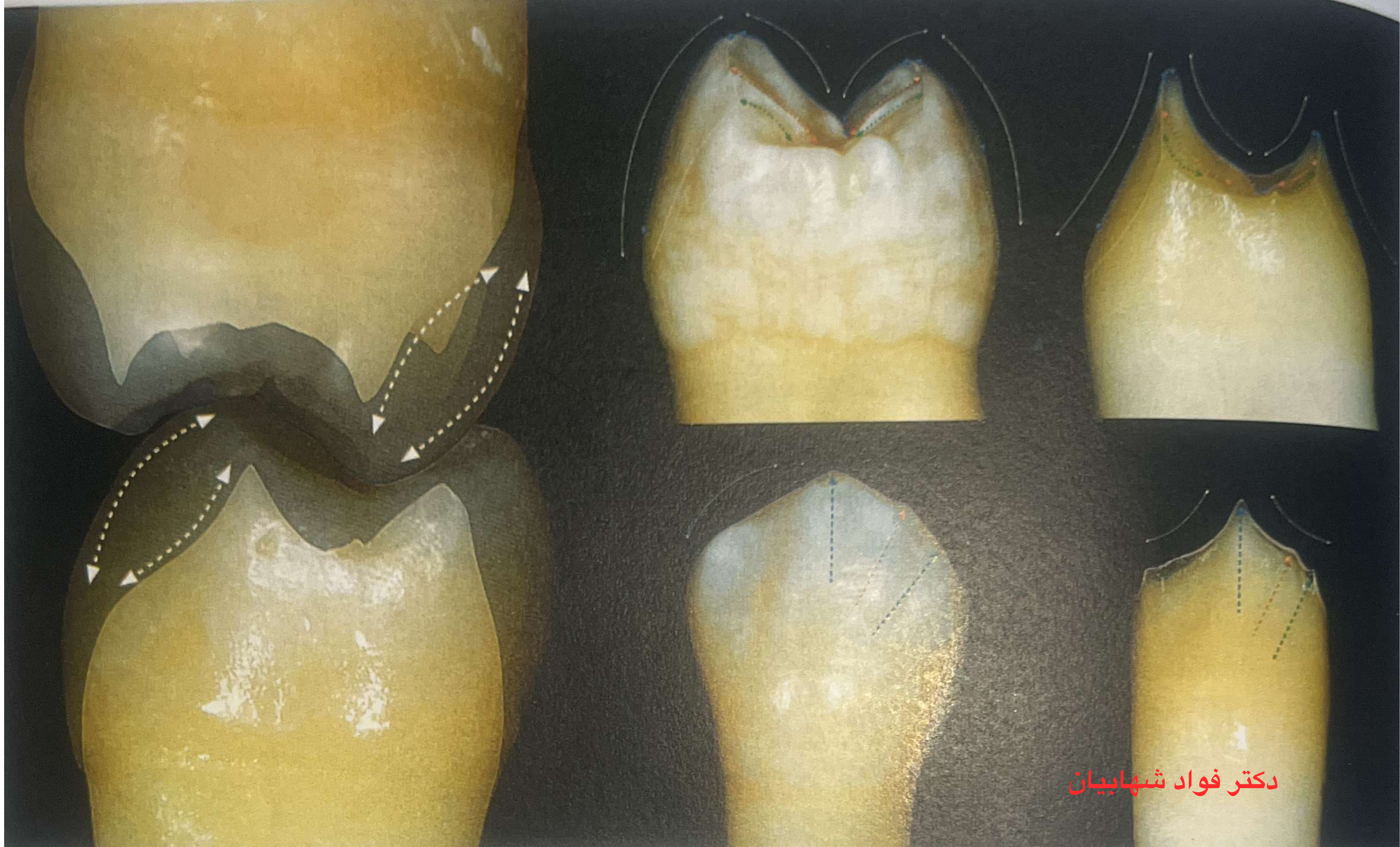

دکتر فواد شهابیان



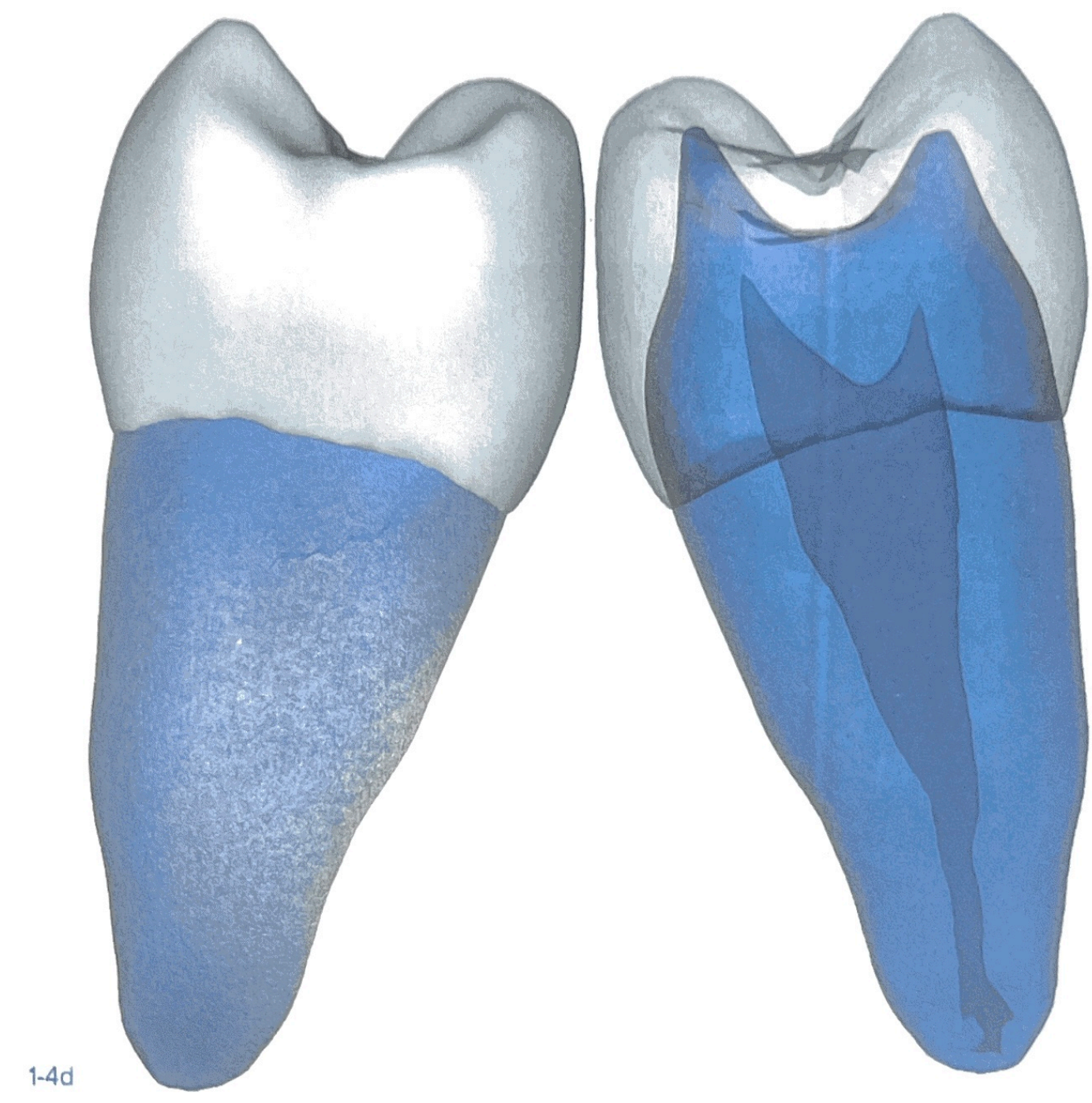

دکتر فواد شهابیان



EXPERIMENTAL



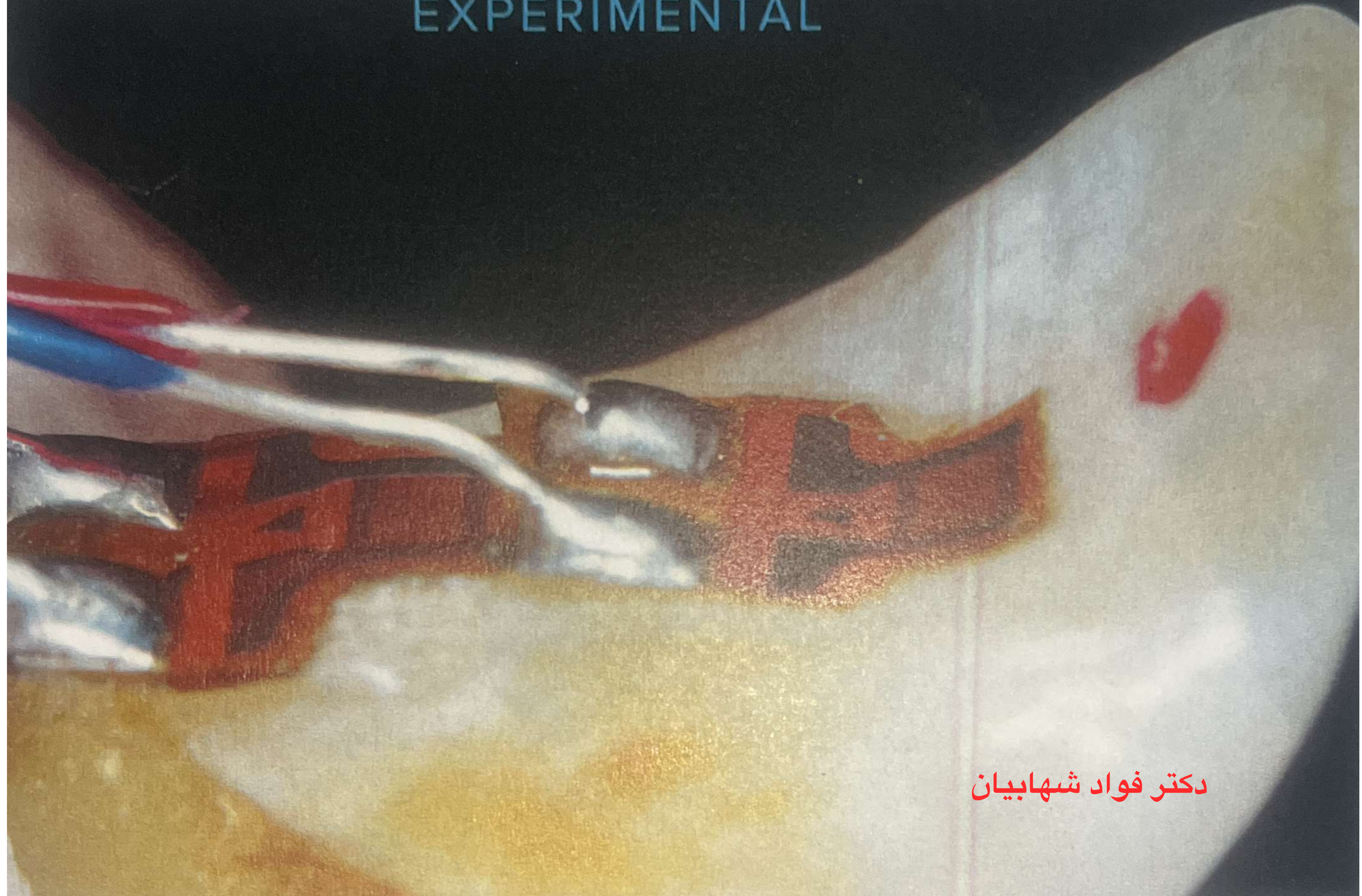

دکتر فواد شهابیان

NUMERICAL



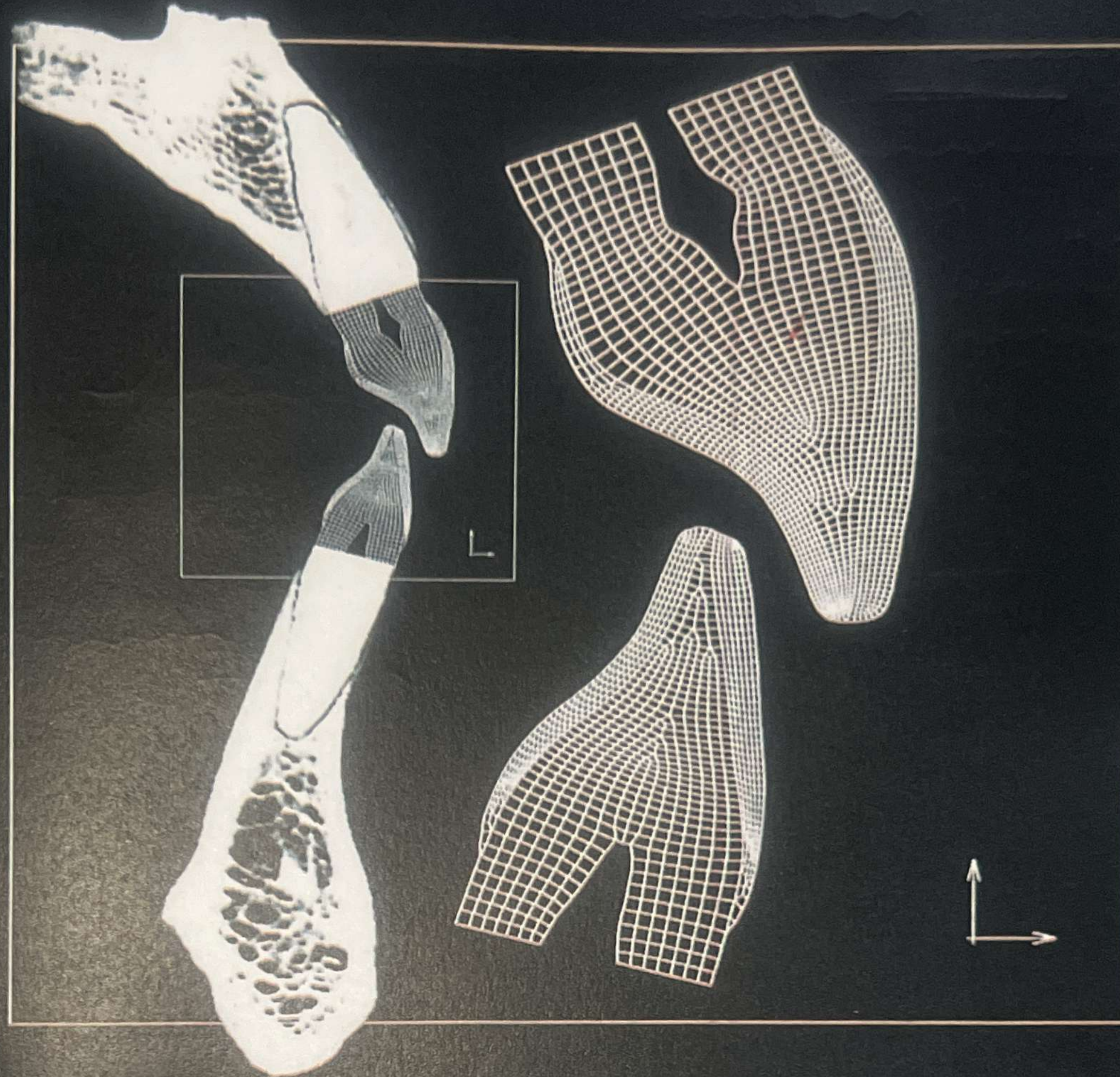

دکتر فواد شهابیان